

Volume 6 Number 2 July, 2015 ISSN 2141-260X



ABOUT JPAP

Journal of Physiology and Pathophysiology (JPAP) is published monthly (one volume per year) by Academic Journals.

Journal of Physiology and Pathophysiology (JPAP) is an open access journal that provides rapid publication (monthly) of articles in all areas of the subject such as effect of different sitting posture on pulmonary function, study of anti-plasmodial and toxicological effects of methanolic bark extract of Chrysophyllum albidum, serum testosterone and morphology of the testes in wistar rats following chronic garlic feeding etc.

The Journal welcomes the submission of manuscripts that meet the general criteria of significance and scientific exce llence. Papers will be published shortly after acceptance. All articles published in JPAP are peer-reviewed.

Submission of Manuscript

Submit manuscripts as e-mail attachment to the Editorial Office at: jpap@academicjournals.org. A manuscript number will be mailed to the corresponding author shortly after submission.

For all other correspondence that cannot be sent by e-mail, please contact the editorial office at: jpap@academicjournals.org.

Journal of Physiology and Pathophysiology will only accept manuscripts submitted as e-mail attachments.

Please read the **Instructions for Authors** before submitting your manuscript. The manuscript files should be given the last name of the first author.

Editor

Dr. Kazi Mirajul Hoque

Scientist and Ramalingaswami Fellow, Molecular Pathophysiology Division, National Institute of Cholera and Enteric Diseases, P-33, CIT Road, Scheme-XM, Beliaghata, Kolkata-700010, INDIA...

Editorial Board Members

Dr. Yan-Qiu YU

Department of Pathophysiology Sri Ramachandra Deemed University, College of Basic Medical Sciences, China Medical University 92.Beier street, Heping District, Shenyang, 110001, P. R. China.

Dr. Wanzala Wycliffe

P.O. Box 11177-Tom Mboya-00400, Nairobi, Kenya...

Venkateswara Rao Gogineni

Research Scientist
University of Illinois College of Medicine at Peoria
Department of Cancer Biology and Pharmacology
One Illini Drive
Peoria, IL 61605
USA

Editorial Team

Dr. Ajibola, Abdulwahid Olabisi Onabanjo University, Ago-lwoye, Nigeria.

Dr. Mostafa Azimzadeh

Dep. of Life Science Engineering, Faculty of New Sciences and Technologies, University of Tehran, Tehran, Iran...

Dr. Birendra Nath Mallick

School of Life Sciences, Jawaharlal Nehru University New Delhi - 110 067, India.

Dr. Ben-zhi CAI

Department of Pharmacology, Harbin medical university, Harbin, 150081, China.

Dr. Linda R. Chambliss.

4440 North Dromedary Rd Panjab University, Phoenix, Arizona 85018, USA.

Dr. Rajesh Chandra Sharma

301 Sai Mahal Co- Hsg. Society, Sector -3, plot no. 40 New Panvel, Navi Mumbai, Maharashtra-410205, India.

Dr. De-Yu Chen,

Shantou University Medical College (SUMC), 22 Xinling Road, Shantou, Guangdong, P. R. China, 515041, China.

Dr. Ayman El-Meghawry El-Kenawy Ali,

22 El-Galaa St., El-Mansoura, Egypt.

Dr. Karunakaran Ganesh Kumar,

Department of Metabolism and Aging, The Scripps Research Institute, 130 Scripps Way, Jupiter, FL-33458, USA.

Dr. Farouk M. F. El-Sabban,

Department of Family Sciences, College for Women, Kuwait University, P.O. Box 5969, Safat 13060 State of Kuwait.

Dr. Majid Hassanpour-Ezatti,

Dept. of Biology, Science School, Shahed Univ. Tehran, Iran.

Dr. Hedef Dhafir El-Yassin,

College of Medicine, University of Baghdad, Bab-Almuadum, Baghdad, Iraq.

Dr. Irawan Satriotomo,

Dept. Comparative Bioscience, University of Wisconsin 2015 linden Dr., Madison, WI 53706, USA.

Dr. Jingdong Li,

Institute of Cardiovascular Disease, Union Hospital, Tongji Medical College, Huazhong University of Science and Technology Wuhan, Hubei Province, 430022, P.R. of China.

Dr. Kazi Mirajul Hoque

3501 St. Paul Street, APT# 819, Baltimore, MD-21218, USA.

Dr. Tao Lianyuan

RM S209, QingNianGongYu, XinKai Road 80#,Dong Dan, Dong Cheng District, Beijing 100005, China.

Journal of Physiology and Pathophysiology

Table of Content: Volume 6 Number 2 July 2015

ARTICLE

Research Article

Effects of exogenous ghrelin on experimental reflux esophagitis model in male rat Seyed Mahdi Mohamadi, Fatemeh Nabavizadeh, Mahdieh Faghihi, Gholamreza Hasanzadeh, Hamideh Afzali and Hamid Sohanaki 6

academicJournals

Vol.6(2), pp. 6-12, July 2015
DOI: 10.5897/JPAP2015. 0098
Article Number: DB7D07154528
ISSN 2141-260X
Copyright © 2015
Author(s) retain the copyright of this article
http://www.academicjoumals.org/JPAP

Journal of Physiology and Pathophysiology

Full Length Research Paper

Effects of exogenous ghrelin on experimental reflux esophagitis model in male rat

Seyed Mahdi Mohamadi¹, Fatemeh Nabavizadeh^{1*}, Mahdieh Faghihi¹, Gholamreza Hasanzadeh², Hamideh Afzali¹ and Hamid Sohanaki¹

¹Department of Physiology, School of Medicine, Tehran University of Medical Sciences, Tehran, Iran. ²Department of Anatomy, School of Medicine, Tehran University of Medical Sciences, Tehran, Iran.

Received 23 May, 2015; Accepted 23 July, 2015

Reflux esophagitis is a common gastrointestinal disorder that affects the quality of life in patients. Esophagitis is a chronic disease that leads to inflammation of the esophagus. Ghrelin is a 28-amino acid peptide that has several endocrine and metabolic effects. The aim of this study was to investigate the effect of ghrelin on the esophagitis. Eighteen wistar rats were divided into three groups of six. Midline laparatomy was performed in the control group. In the gastroesophageal reflux disease (GERD) and GERD+Ghrelin groups, esophagitis was induced by method of Omura. Rats in GERD+Ghrelin group received 4 i.p. injections of 25 ng/g body weight ghrelin. The amount of gastric acid secretion and esophageal blood flow were measured. Gastric acid in GERD+Ghrelin group increased significantly when compared to control and GERD groups. The epithelium thickness and papillae of lamina properia length in GERD group increased significantly compared to the control group. The difference in papillae of lamina properia length between GERD and GERD+Ghrelin was statistically significant. Esophageal blood flow in GERD+Ghrelin group increased significantly in comparison with GERD group. Treatment with ghrelin could reduce esophageal mucosal damage followed by chronic exposure of acid and other gastric contents.

Key words: Reflux esophagitis, ghrelin, blood flow, gastric acid, mucosal damage, rat.

INTRODUCTION

Gastroesophageal reflux disease (GERD) is a common gastrointestinal disorder in the world known with specific symptoms such as heartburn and acid regurgitation (Klauser et al., 1990). It has been proven that GERD is a major etiologic factor which causes inflammatory and neoplastic disorders in the upper gastrointestinal tract (Koufman, 1991). Chronic exposure to gastric contents such as acid, pepsin, trypsin and bile acids with esophageal squamous epithelium is the main initiating

factors of this processes (Dodds et al., 1982).

In chronic reflux, gastric acid can cause several degrees of esophageal mucosal injuries like basal cell hyperplasia, mucosal thickening and lamina papillae elongation. In most patients, damaged epithelium heals through squamous cell regeneration and sometimes via a metaplastic process called Barrett's esophagus which is the major risk factor for esophageal adenocarcinoma p (Spechler, 2002). It has been reported that GERD

*Corresponding author. E-mail: nabavizadeh@tums.ac.ir; Tel: +98(21)66419484.

Author(s) agree that this article remain permanently open access under the terms of the <u>Creative Commons Attribution</u>

License 4.0 International License

revalence in western countries ranges from 10 to 48 % (Heading, 1999). Major GERD symptoms occur at least monthly in 18.4% of the urban population in Tehran district (Nouraie et al., 2007).

Ghrelin, a 28-animo acid peptide which mainly releases from the stomach is known as endogenous ligand of growth hormone secretagogue receptor (Kojima and Kangawa, 2005). Although, this hormone primarily stimulates growth hormone release, further studies revealed its several endocrine functions like anti-inflammatory characteristics (Arvat et al., 2001; Chang et al., 2003; Xia et al., 2004).

Ghrelin exerts its anti-inflammatory actions via inhibiting pro-inflammatory cytokines (Chang et al., 2003; Xia et al., 2004) in a set of gastrointestinal diseases such as inflammatory bowel disease in particular crohn's disease and pancratitis (DeBoer, 2011; Warzecha et al., 2010). Therapeutic features of ghrelin are shown in animal models of colitis (Gonzalez–Rey et al., 2006; Konturek et al., 2009). It exerts gastro protection against stress induced damage, ischemia reperfusion injury, and ethanol induced lesions (Brzozowski et al., 2004; Brzozowski et al., 2006; Konturek et al., 2006). Golestan et al. (2011), showed ghrelin protective effects against acetaminophen-induced liver injury in rats.

Therefore, the aim of the present study was to investigate the effects of exogenous ghrelin on histopathological changes of esophageal tissue, gastric acid secretion and esophageal blood flow in the Omura model of rat esophagitis (Golestan et al., 2011).

MATERIALS AND METHODS

Ghrelin powder (24159; AnaSpec) was dissolved in sterile water (1mg/ml) and stored at -20 °C until the day of administration. Before use, ghrelin diluted with 0.9% saline to the final concentration (25 $\,$ ng/µl) for intraperitoneal administeration.

Animals

Experimental protocol was approved by the institutional care and committee of Tehran university of medical sciences. Eighteen male Wistar rats weighing 180 to 250 g were housed in 3 groups of 6 rats per cage. Rats maintained in a temperature controlled room with a 12 h light/dark cycle, and allowed to access water and standard laboratory food ad libitum. Animals were adapted for at least 7 days before starting the experiments.

GERD induction

GERD model induction was performed according to the method of Omura et al. (1999). Rats were first anesthetized with intraperitoneal (i.p.) injection of ketamine (50 mg/kg) and xylazin (10 mg/kg) mixture after 24 h of fasting. After prep, midline laparatomy was done via sub- xyphoid approach. The transitional region between the forestomach and the glandular portion was ligated using 2 to 0 silk thread to enhance gastric acid reflux into the esophagus. The duodenum near the pylorus was wrapped with a piece of 18Fr Nelaton catheter. To prevent catheter dislodgment.

edge of the catheter was sutured to the serosa layer of the pylorus using a 5 to 0 nylon thread. Rats were sacrificed 15 days post operation. Sham operated rats were used as controls. In another experiment, 6 rats with chronic reflux esophagitis received 4 i.p. injections of 25 ng/g body weight ghrelin at 5, 8, 11, and 14 days after surgery to evaluate the effects of ghrelin on inflammation development. In control group, animals received normal saline instead.

Gastric acid measurement

After GERD induction, rats had free access to food and water for 14 days except for the last 24 h of fasting period prior to the experiment. Tracheostomy was performed under general anesthesia with sodium thiopental (50 mg/kg i.p.). To prevent gastric reflux, cervical esophagus was then ligated. Laparatomy was done and a polyethylene tube (2.5 mm O.D., 10 cm length) was placed into the stomach via duodenal transverse incision. Gastric lavage was performed several times with 1 to 2 ml of 37°C normal saline. Animals were also allowed to have 30 min recovery. Basal acid secretion was measured with a digital titrator (Basic titrino, Metrohm, 749).

Blood flow measurement

Immediately after gastric content sampling, esophagus blood flow was measured with laser Doppler flow meter (Moor Instrument, VMS-LDF, UK). The probe was placed on the lower esophagus, and fixed with a special holder to measure esophageal blood flow as perfusion unit and reported as baseline percentage.

Histological assessment

At day 15, after measurement of gastric acid and esophagus blood flow, lower esophagus samples were removed and fixed in 10% buffered-formaldehyde solution. Tissue sections were stained with hematoxyline-eosin dyes and studied with Optika light microscope equipped with a digital camera. Epithelium thickness and the papillae of the lamina propria elongation into the epithelial surface were measured.

Statistical analysis

Data were expressed as mean \pm SEM. One way and two way analysis of variances with Tukeys post-hock test were used to analyze differences between groups. P<0.05 was considered statistically significant.

RESULTS

Effect of ghrelin on papillae elongation

Papilla length was increased in both GERD (111.63 \pm 6.58 μ m) and GERD+Ghrelin (88.07 \pm 3.78 μ m) groups compared with control group (48.90 \pm 3.18 μ m) (P<0.05). This increase however, in GERD group is statistically more than GERD+Ghrelin group (P<0.05) (Figure 1).

Effect of ghrelin on epithelium thickness

This study results showed that GERD induction increased

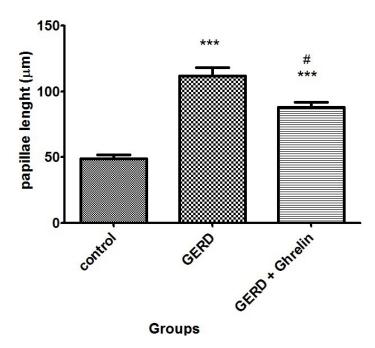

Figure 1. Comparison of the lamina properia papillae length between groups (n=6 in each group), Data presented as Mean±SEM. "P<0.001 vs. control group. #p<0.01 vs. GERD group.

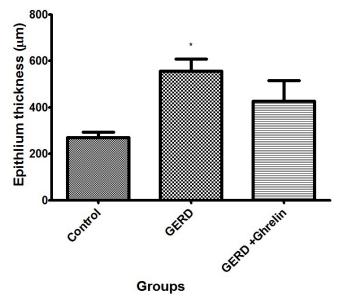

Figure 2. Comparison of the epithelium thickness between groups (n=6 in each group), Data presented as Mean±SEM. *P<0.05 vs. control group. GERD: gastroesophageal reflux disease.

epithelium thickness in GERD group (555.73 \pm 52.55 μ m) compared with control (269.69 \pm 23.88 μ m) (P<0.05). Ghrelin injection could decrease epithelium thickness (476.81 \pm 89.74 μ m) compared with control group (Figure 2).

Effects of ghrelin on animals' weight

GERD induction significantly decreased animals' body weight weight (165.16 \pm 10.18 g) on day 14, in comparison with control (206.16 \pm 6.43 g) (p < 0.01). Treatment with

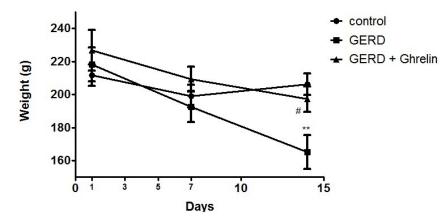

Figure 3. Animals' body weights on days 1, 7 and 14 after GERD induction. (n=6 in each group), Data were presented as Mean±SEM. ** P<0.01 vs. control group. #P<0.05 vs. GERD+Ghrelin group. GERD: gastroesophageal reflux disease.

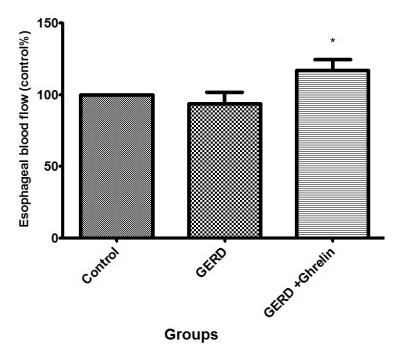

Figure 4. Comparison of esophagal blood flow between groups (n=6 in each group), Data were presented as Mean±SEM * P<0.05 vs. GERD group. GERD: gastroesophageal reflux disease.

ghrelin (197.16±7.6 g) could stop GERD induced weight reduction and improved animals' weight similar to those in control group. In addition, statistical analysis showed no statistically difference between experimental groups on days 1 and day 7 (Figure 3).

Effects of ghrelin on esophagus blood flow

Measurement of blood flow showed no significant

differences between control versus GERD animals. Intraperitoneal (Ip) injection of ghrelin significantly increased esophageal blood flow in comparison with GERD group (P<0.05) (Figure 4).

Effects of ghrelin on gastric acid secretion

The study results revealed no significant differences in gastric acid secretion between experimental groups

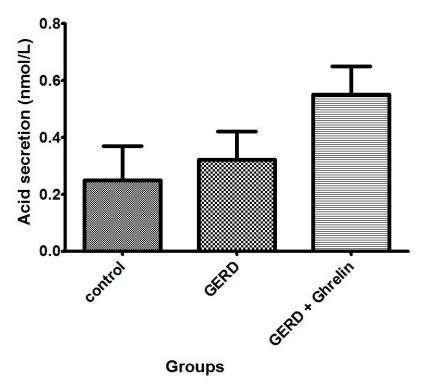

Figure 5. Comparison of gastric acid secretion between groups (n=6 in each group), Data were presented as Mean±SEM

(Figure 5).

DISCUSSION

In the present study, mild ghrelin stimulatory effects on gastric acid secretion and gastric emptying compared with control animals were showed. Increased gastric emptying may be mediated through amplified gastric movements followed by decreased acid, pepsin and other gastric contents exposed to the esophagus. In rat, ghrelin has shown to increase gastric acid secretion, frequency and intensity of gastric movements in a dose dependent manner (Masuda et al., 2000). In ghrelin receptor knockout mice, ghrelin could not increase gastric emptying while in wild type animal, it could increase it dose dependently (Yang et al., 2013). Ghrelin could also increase contraction or relaxation amplitude of the smooth muscle strips in the presence of electrical field stimulation in an escalating dose model (Yang et al., 2013). Gastric emptying was also shown to be increased based on Dornonville et al. (2004) study.

Mucosal blood flow plays an important role in protecting against mucosal damage. Many experimental studies have shown that exposure of gastric mucosa to potentially noxious environment results in little or no damage if adequate blood flow exists (Sorbye and Svanes, 1994). Adequate blood flow can play its role

with supplying the mucosa with oxygen, bicarbonate and nutritious substances, and removing carbon dioxide, hydrogen ions and toxic agents diffusing from the gastric lumen (Allen et al., 1993). Mucosal hypoxia causes hydrogen ion accumulation in the mucosa followed by gastric acidification and ulcer development (Allen et al., 1993). Mucosal acidification is an important predictor of mucosal bleeding (Fiddian-Green and Baker, 1987). Bleeding can reduce blood flow and consequently increase gastric mucosal damage (Kwiecien et al., 2007). Duodenal mucosal hypoxia inhibits ulcers healing (Leung et al., 1989).

The therapeutic effect of ghrelin on gastric and duodenal ulcers is indirect and depends on the release of IGF-1 (Ceranowicz et al., 2009). Ghrelin increases GH and IGF-1 serum levels in rats with intact pituitary gland. This effect is associated with accelerated gastric and duodenal healing. According to this study, growth hormone effects can directly and indirectly mediate through IGF-1 (Ceranowicz et al., 2009). In this study, improved esophageal mucosal blood flow in ghrelin treated animals may be mediated through indirect IGF-1 stimulation. Food intake can cause weight gain, and has an important role in the regulation of gastrointestinal mucosal growth (Tabata and Johnson, 1986; Dembiński et al., 2004).

Dietary content may have direct or indirect impact on mucosal growth (Dembinski et al., 1984). On the other

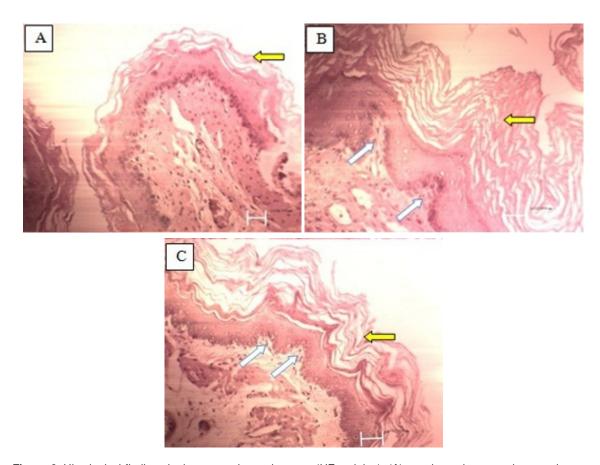

Figure 6. Histological findings in three experimental groups (HE staining). (A) esophagual mucosa in control group. (B) Esophagal mucosa in GERD group. The epithelium was markedly thickened (yellow arrows). Also note the lamina properia papillae elongation into the epithelium (white arrows). (C) Esophageal mucosa in GERD+Ghrelin group. Changes in part B had a lower degree than in part C.

hand, starvation (Dembiński et al., 2004) or parenteral nutrition (Steiner et al., 1968), can cause atrophy of the stomach and intestinal mucosa. Ghrelin has an orixigenic effect and is capable to increase appetite and food intake. In this study, administration of ghrelin could prevent GERD induced weight loss. This effect may partially be due to an increase in food intake. Studies also showed that ghrelin can significantly increase gastric and duodenal mucosal blood flow. As mentioned earlier, this effect maybe mediated through IGF-1 (Warzecha et al., 2006). IGF-1 has been shown to have vasodilatory effects and can increase tissue blood flow (Walsh et al., 1996; Hasdai et al., 1998). Delayed gastric emptying is a risk factor for GERD and affects approximately 10 to 40% of patients (Festi et al., 2009).

Ghrelin can increase gastric emptying rate and consequently reduce gastric acid reaching to the esophagus. This phenomenon can prevent extensive damage due to gastric acid reflux. Ismail-beigi et al. (1970) reported that hyperplasia of the squamous epithelium and elongation of papillae of lamina properia are the indicative of low grade mucosal damage due to

GERD. Omura et al. (1999) reported that histological changes caused by surgically induced esophagitis in rats are thickness of squamous epithelium and elongation of the papillae of the lamina properia (Figure 6). In the present study, treatment with ghrelin reduced the thickness of the squamous epithelium and lamina properia papillae length in comparison with GERD group. These ghrelin effects may be governed through increased mucosal blood flow and esophageal mucosal protection against damaging elements. Ghrelin antiinflammatory effects have also been shown in rat acetaminophen-induced liver injury and celiac disease model in our previous studies (Golestan et al., 2010; Nikoukar et al., 2014). Therefore, ghrelin healing outcome in GERD induced esophagitis may also be mediated through its anti-inflammation mechanism.

In all, this study has its own shortcomings which make it rather difficult to reach a clear understanding on ghrelin possible mechanisms. The study preliminary results showed ghrelin effectiveness in GERD induced esophagitis healing process. More investigations are still needed to clarify exact mechanisms and unanswered

questions.

ACKNOWLEDGEMENT

This experiment was supported by grant from Tehran University of Medical Sciences.

Conflict of interest

The authors have none to declare.

REFERENCES

- Allen A, Flemstrom G, Garner A, Kivilaakso E (1993). Gastroduodenal mucosal protection. Physiol. Rev. 73(4):823-857.
- Arvat E, Maccario M, Di Vito L, Broglio F, Benso A, Gottero C, Papotti M, Muccioli G, Dieguez C, Casanueva FF (2001). Endocrine activities of ghrelin, a natural growth hormone secretagogue (GHS), in humans: comparison and interactions with hexarelin, a nonnatural peptidyl GHS, and GH-releasing hormone 1. J. Clin. Endocrinol. Metab. 86(3):1169-1174.
- Brzozowski T, Konturek P, Konturek S, Kwiecień S, Drozdowicz D, Bielanski W, Pajdo R, Ptak A, Nikiforuk A, Pawlik W (2004). Exogenous and endogenous ghrelin in gastroprotection against stress-induced gastric damage. Regul. Pept. 120(1):39-51.
- Brzozowski T, Konturek P, Sliwowski Z, Drozdowicz D, Kwiecien S, Pawlik M, Pajdo R, Konturek S, Pawlik W, Hahn E (2006). Neural aspects of ghrelin-induced gastroprotection against mucosal injury induced by noxious agents. J. Physiol. Pharmacol. 57:63-76.
- Ceranowicz P, Warzecha Z, Dembinski A, Sendur R, Cieszkowski J, Ceranowicz D, Pawlik W, Kuwahara A, Kato I, Konturek P (2009). Treatment with ghrelin accelerates the healing of acetic acid-induced gastric and duodenal ulcers in rats. Acta. Physiol. Pol. 60(1):87.
- Chang L, Du J-B, Gao L-R, Pang Y-Z, Tang O (2003). Effect of ghrelin on septic shock in rats. Acta Pharmacol. Sin. 24 (1):45-49.
- DeBoer MD (2011). Use of ghrelin as a treatment for inflammatory bowel disease: mechanistic considerations. Int. J. Pept. p 8.
- Dembiński A, Warzecha Z, Ceranowicz P, Pawlik M, Dembiński M, Kabat K, Konturek S, Kownacki P, Hładki W, Pawlik W (2004). Influence of central and peripheral administration. J. Physiol. Pharmacol. 55(1):223-237.
- Dembinski AB, Yamaguchi T, Johnson LR (1984). Stimulation of mucosal growth by a dietary amine. Am. J. Physiol. 247:G352-G356.
- Dodds WJ, Dent J, Hogan WJ, Helm JF, Hauser R, Patel GK, Egide MS (1982). Mechanisms of gastroesophageal reflux in patients with reflux esophagitis. N. Engl. J. Med. 307(25):1547-1552.
- Dornonville de la Cour C, Lindström E, Norlén P, Håkanson R (2004). Ghrelin stimulates gastric emptying but is without effect on acid secretion and gastric endocrine cells. Regul. Pept. 120(1):23-32.
- Festi D, Scaioli E, Baldi F, Vestito A, Pasqui F, Di Biase AR, Colecchia A (2009). Body weight, lifestyle, dietary habits and gastroesophageal reflux disease. World journal of gastroenterology: World. J. Gastroenterol. 15(14):1690.
- Fiddian-Green RG, Baker S (1987). Predictive value of the stomach wall pH for complications after cardiac operations: comparison with other monitoring. Crit. Care Med. 15(2):153-156.
- Golestan Jahromi M, Nabavizadeh F, Vahedian J, Nahrevanian H, Dehpour A-R, Zare-Mehrjardi A (2010). Protective effect of ghrelin on acetaminophen-induced liver injury in rat. Peptides 31(11):2114-2117
- Gonzalez–Rey E, Chorny A, Delgado M (2006). Therapeutic action of ghrelin in a mouse model of colitis. Gastroenterology 130(6):1707-1720.
- Hasdai D, Rizza RA, Holmes DR, Richardson DM, Cohen P, Lerman A (1998). Insulin and insulin-like growth factor-I cause coronary vasorelaxation *in vitro*. Hypertension 32(2):228-234.
- Heading RC (1999). Prevalence of upper gastrointestinal symptoms in

- the general population: a systematic review. Scand. J. Gastroenterol. Suppl. 231:3-8.
- Ismail-Beigi F, Horton PF, Pope CE (1970). Histological consequences of gastroesophageal reflux in man. Gastroenterology 58(2):163-174.
- Klauser AG, Schindlbeck NE, Muller-Lissner SA (1990). Symptoms in gastro-oesophageal reflux disease. Lancet 335(8683):205-208.
- Kojima M, Kangawa K (2005). Ghrelin: structure and function. Physiol. Rev. 85(2):495-522.
- Konturek P, Brzozowski T, Engel M, Burnat G, Gaca P, Konturek S (2009). Ghrelin ameliorates colonic inflammation. Role of nitric oxide and sensory nerves. J. Physiol. Pharmacol. 60(2):41.
- Konturek PC, Brzozowski T, Walter B, Burnat Ġ, Hess T, Hahn EG, Konturek SJ (2006). Ghrelin-induced gastroprotection against ischemia–reperfusion injury involves an activation of sensory afferent nerves and hyperemia mediated by nitric oxide. Eur. J. Pharmacol. 536(1):171-181.
- Koufman JA (1991). The otolaryngologic manifestations of gastroesophageal reflux disease (GERD): a clinical investigation of 225 patients using ambulatory 24-hour pH monitoring and an experimental investigation of the role of acid and pepsin in the development of laryngeal injury. Laryngoscope 101(4 Pt 2 Suppl 53):1-78.
- Kwiecien S, Pawlik M, Sliwowski Z, Kwiecien N, Brzozowski T, Pawlik W, Konturek S (2007). Involvement of sensory afferent fibers and lipid peroxidation in the pathogenesis of stress-induced gastric mucosa damage. J. Physiol. Pharmacol. 58:149.
- Leung FW, Reedy TJ, Van Deventer GM, Guth PH (1989). Reduction in index of oxygen saturation at margin of active duodenal ulcers may lead to slow healing. Dig. Dis. Sci. 34(3):417-423.
- Masuda Y, Tanaka T, Inomata N, Ohnuma N, Tanaka S, Itoh Z, Hosoda H, Kojima M, Kangawa K (2000). Ghrelin stimulates gastric acid secretion and motility in rats. Biochem. Biophys. Res. Commun. 276(3):905-908.
- Nikoukar L, Nabavizadeh F, Mohamadi S, Moslehi A, Hassanzadeh G, Nahrevanian H, Agah S (2014). Protective effect of ghrelin in a rat model of celiac disease. Acta Physiol. Hung. 101(4):438-447.
- Nouraie M, Razjouyan H, Assady M, Malekzadeh R, Nasseri-Moghaddam S (2007). Epidemiology of gastroesophageal reflux symptoms in Tehran, Iran: a population-based telephone survey. Arch. Iran Med. 10(3):289-294.
- Omura N, Kashiwagi H, Chen G, Suzuki Y, Yano F, Aoki T (1999). Establishment of surgically induced chronic acid reflux esophagitis in rats. Scand. J. Gastroenterol. 34(10):948-953.
- Sorbye H, Svanes K (1994). The role of blood flow in gastric mucosal defence, damage and healing. Dig. Dis. 12(5):305-317.
- Spechler SJ (2002). Clinical practice. Barrett's Esophagus. N. Engl. J. Med. 346(11):836-842.
- Steiner M, Bourges HR, Freedman LS, Gray SJ (1968). Effect of starvation on the tissue composition of the small intestine in the rat. Am. J. Physiol. 215(1):75-77.
- Tabata K, Johnson LR (1986). Ornithine decarboxylase and mucosal growth in response to feeding. Am. J. Physiol. 251(2 Pt 1):G270-G274.
- Walsh MF, Barazi M, Pete G, Muniyappa R, Dunbar JC, Sowers JR (1996). Insulin-like growth factor I diminishes in vivo and in vitro vascular contractility: role of vascular nitric oxide. Endocrinol. 137(5):1798-1803.
- Warzecha Z, Ceranowicz P, Dembinski A, Cieszkowski J, Kusnierz-Cabala B, Tomaszewska R, Kuwahara A, Kato I (2010). Therapeutic effect of ghrelin in the course of cerulein-induced acute pancreatitis in rats. J. Physiol. Pharmacol. 61(4):419.
- Warzecha Z, Dembiński A, Ceranowicz P, Dembiński M, Cieszkowski J, Bielański W, Pawlik WW, Kuwahara A, Kato I (2006). Dual agedependent effect of ghrelin administration on serum level of insulinlike growth factor-1 and gastric growth in young rats. Eur. J. Pharmacol. 529(1):145-150.
- Xia Q, Pang W, Pan H, Zheng Y, Kang J-S, Zhu S-G (2004). Effects of ghrelin on the proliferation and secretion of splenic T lymphocytes in mice. Regul. Pept. 122(3):173-178.
- Yang CG, Wang WG, Yan J, Fei J, Wang ZG, Zheng Q (2013). Gastric motility in ghrelin receptor knockout mice. Mol. Med. Rep. 7(1):83-88.

Journal of Physiology and Pathophysiology

Related Journals Published by Academic Journals

- Journal of Physiotherapy and Occupational Therapy
- Journal of Parasitology and Vector Biology
- Clinical Reviews and Opinions
- Journal of Clinical Pathology and Forensic Medicine
- Journal of Infectious Diseases and Immunity
- International Journal of Nutrition and Metabolism
- Journal of Dentistry and Oral Hygiene

academicJournals